

paper 7

by Retno Supriyanti

Submission date: 21-Mar-2023 11:43PM (UTC+0700)

Submission ID: 2042779907

File name: 27248-57982-1-PB-2.pdf (691K)

Word count: 6178

Character count: 33035

Calculating the area of white spots on the lungs of patients with COVID-19 using the Sauvola thresholding method

Retno Supriyanti¹, Muhammad Rifqi Kurniawan¹, Yogi Ramadhani¹, Haris Budi Widodo²

¹Department of Electrical Engineering, Faculty of Engineering, Jenderal Soedirman University, Purwokerto, Indonesia

²Department of Dentistry, Faculty of Medical, Jenderal Soedirman University, Purwokerto, Indonesia

Article Info

Article history:

Received Jan 22, 2022

Revised Aug 23, 2022

Accepted Sep 23, 2022

Keywords:

COVID-19
Sauvola Thresholding
Screening
White spots
X-Ray image

ABSTRACT

Coronavirus disease 2019 (COVID-19) is a pandemic that has occurred in the world since 2019. Researchers have carried out various ways in dealing with this disease, starting from the screening stage to the stage of treatment and therapy for COVID-19 patients. As the gateway to the COVID-19 problem, screening has an essential role in a diagnosis that leads to appropriate treatment. In this paper, we will focus on the screening stage using digital image processing techniques, namely in calculating the area of white spots in the lungs of COVID-19 patients. The white patches are an early indication of how badly COVID-19 is attacking the patient. We use X-Ray Thorax image objects as research data in this paper. Although the current experimental results show that this method has a successful performance of 71.11%, it is pretty promising for further development due to its simplicity.

This is an open access article under the [CC BY-SA](#) license.



Corresponding Author:

Retno Supriyanti

Department of Electrical Engineering, Faculty of Engineering, Jenderal Soedirman University

Blater Campus, Jl. Mayjend Sungkono KM 5, Blater, Purbalingga-53371, Indonesia

Email: retno_supriyanti@unsoed.ac.id

1. INTRODUCTION

At the end of December 2019, there was an outbreak of an unknown pneumonia disease with no known cause in Wuhan, Hubei Province, China. A group of patients is admitted with an initial diagnosis of pneumonia of unknown etiology; these patients are epidemiologically associated with seafood and wet animals from a wholesale market in Wuhan, Hubei Province, China [1], [2]. In early January 2020, the virus that causes this mysterious pneumonia was identified as a new type of coronavirus (nCoV) named Severe Acute Respiratory Syndrome Coronavirus 2 (SARS-CoV-2), while the name of the disease is called coronavirus disease 2019 (COVID-19). COVID-19 has spread globally rapidly, so that in March 2020, COVID-19 was officially declared a pandemic by the World Health Organization (WHO) [3]. The number of COVID-19 cases in Indonesia as of November 2021 is the number of confirmed positive patients; 4,251,423 people, 4,099,399 recovered patients, and 143,685 dead patients [4].

The SARS-Cov 2 virus can be transmitted through physical contact and respiratory droplets. This virus attacks the human respiratory system, especially the lungs. At the beginning of infection, the victim will experience general symptoms such as fever, cough, fatigue, difficulty breathing, sputum production, dyspnoea, hemoptysis, headache, diarrhea, and lymphopenia. These symptoms will appear after an incubation period of about 5.2 days, depending on the condition of the immune system and the patient's age [2]. In order to detect the SARS-Cov 2 virus in the body, there are two methods can be done, namely a rapid test by taking a blood sample to check whether Immunoglobulin G (IgG) and Immunoglobulin M (IgM) antibodies are formed in the body and a polymerase chain reaction (PCR) swab test by testing a sample of

mucus produced by the body taken from the nose and throat [5]. In addition to conducting a clinical examination, diagnosis of lung disease can be made through a chest x-ray, the image of the Thorax X-ray will be diagnosed to determine the patient's lung condition. On X-ray results, normal lungs will look like black shadows. However, in patients infected with the coronavirus, white spots indicate the presence of fluid in the lung cavity, known as ground glass opacity (GGO). GGO in patients with COVID-19 is located in the periphery or posterior, especially in the lower lobe; GGO with inter/intra-lobular septal thickening or bilateral, peripheral, and basal consolidation can also be found. This accumulation of fluid can cause the sufferer to have difficulty breathing and even cause death [6].

Some research regarding GGO are as follows: Kang *et al.* [7] conducted preliminary research on optimizing computed tomography parameters in detecting CGNs in lung cancer screening cases. Shao *et al.* [8] performed feature extraction on PET images and CT scans to monitor the growth of invasive adenocarcinoma (IAC) in early-stage lung cancer. Huang *et al.* [9] attempted to clarify the difference between pure GGO nodules and prognosis by using patients who had pure GGO to participate in their research. In addition, they also reviewed 404 lung cancer patients who had received cancer resection from July 2014 to March 2015 to verify the conclusions of their research. Ichikawa *et al.* [10] investigated the relationship between GGO visibility and signal-to-noise-based physical detection index in the low dose computed tomography (LDCT) model by analyzing a set of images obtained from 12 types of multidetector row computed tomography (MDCT). Hotta *et al.* [11] conducted a study by reviewing 34 adenocarcinoma patients with multiple ground-glass nodules in the Southeast Asian population in order to obtain individual characteristics. Xue *et al.* [12] conducted a study to determine the relationship between neutrophil-lymphocyte ratio (NLR) and the growth of GGO in lung cancer. The method they used included all patients with acute renal failure (ARF) in this study, monitored, and followed up on the patients based on the variation in ARF growth recorded. The parameters used were age, sex, smoking history, histology, tumor size, and stage of cancer present in the patient. Next, they calculated signal to noise using SPSS software. Chen *et al.* [13] identified the GGO model's innovation by sequencing the size of the GGO to determine the priority scale of surgical operations by doctors based on the results of CT scans. Li *et al.* [14] carried out research to extract CT features associated with ground-glass nodule pathology so that they could provide an accurate diagnosis. The method used was patients with ground glass nodules from March 2016 to October 2019 who had undergone surgery and then monitored their GGO progress based on the extracted CT features. Cheng *et al.* [15] reviewed synchronous multiple primary lung cancer (SMPLC) cases in patients who had undergone surgery and then underwent epidermal growth factor receptor tyrosine kinase inhibitors (EGFR-TKI) within 12 months of surgery. Wang *et al.* [16] in their research, built an objective and accurate prediction in assessing the pathology of GGO by extracting the parameter features of p53 expression. Ye *et al.* [17] conducted research using deep learning methods in identifying GGO. Their research used images from the lung image database consortium and image database resource initiative (LIDC-IDRI). Qu *et al.* [18], Their research is motivated by the increasing number of cases due to GGO. So, they researched to investigate and evaluate surgical resection procedures related to ARF cases in the hospital where they worked. Firmino *et al.* [19] highlighted the importance of conducting a review of the use of computer-aided diagnosis (CAD) in identifying lung cancer, particularly the identification of GGO. Chillakuru *et al.* [20] developed a deep learning model to evaluate computer vision in identifying axial slices of the lung for less surgical resection. Pizzi *et al.* [21] extracted radiomic features from CT scanned GGO images using machine learning as an early diagnosis of acute lung disease. Toledo *et al.* [22] developed a small optical depth sensor (ODS) instrument that collects the daily average aerosol optical depth (AOD) and detects cloud characteristics both on Earth and on Mars from their observatory. Yi-Feng *et al.* [23] evaluated lung biopsies' diagnostic performance and safety under CT fluoroscopy control by performing automated biopsies on several patients. Wang *et al.* [24] analyzed high-resolution computed tomography (HRCT) features of pure ground-glass nodules (GGN) to treat patients with adenocarcinoma. Peng *et al.* [25] conducted research using the lung inflammation index to score the level of lung inflammation associated with the severity of COVID-19.

Referring to all the research results above, we can be concluded that GGO can be a reference in predicting the presence of abnormalities in the lungs. Various methods have been carried out in analyzing the relationship between GGO and lung-related diseases. Previously, we had conducted research based on image processing on several types of medical image modalities [26]–[29]. However, to the best of our knowledge, there has been no research on the relationship between lung infection and COVID-19 based on X-ray image segmentation of the lungs, especially the presence of GGO. In other hand, GGO in the lungs can be analyzed using image processing digital, where currently digital image processing is growing rapidly and can be used in the medical world to analyze X-ray images, so it can assist medical personnel in identifying an abnormality or disease. Therefore, this paper develops a system for determining the degree of lung infection due to COVID-19 using the Sauvola thresholding method. In addition, this system will calculate the area and

number of white spots found in the lungs of COVID-19 sufferers. The purpose of this research is to transfer the knowledge of medical personnel who are experienced in detecting white patches X-rays of the lungs into a system so that less experienced medical personnel can detect them more quickly and accurately.

2. PROPOSED METHOD

In this research, we focus our algorithm on pre-processing a lung X-ray image based on the tuned tri-threshold fuzzy intensification operators method before segmenting; then, we will segment the lungs and white patches on the X-ray images of the thorax using the Sauvola thresholding method. After successfully segmenting the lungs, we calculated the lung area and spots white with pixel units using the Sauvola thresholding method. Then we evaluate the performance of the Sauvola thresholding method in image processing X-rays of normal lungs and X-ray images of the lungs of patients with COVID-19. The algorithm proposed in this paper is described in Figure 1.

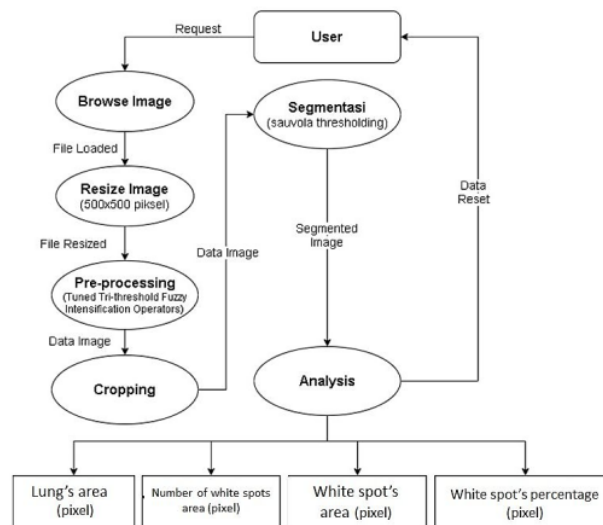

Figure 1. Proposed algorithm

3. METHOD

3.1. Data


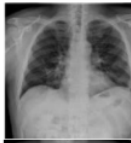




In this experiment, we used secondary data in the form of X-ray images of the lungs which became the standard database in research with lung image objects for normal patients. As for COVID-19 patients, we also use X-ray images of the lungs, which is also a database of lung objects affected by COVID-19. There are two kinds of data type and divided into two groups of data are used: X-ray image of the lungs of a patient with COVID-19 obtained from the Italian Society of Medical and Interventional Radiology [30] and X-ray image data of patients' lungs normal data obtained from the websites www.kaggle.com [31], and radiopaedia.org [32]. The amount of data used in this study is as much as 95 data, of which 45 data are X-ray image data of the patient's lungs COVID-19 and 50 other data are X-ray image data of normal patients. Table 1 shows an example of the research data we used in this experiment. In this research, we only use 95 X-ray images of the lungs because this number is sufficient to represent the object's condition in actual conditions. We hope that with the pilot data of 95, this data will be used as a template when implementing this system on actual data in relevant conditions.

3.2. Tuned tri-threshold fuzzy intensification operator

This method will modify the histogram value using fuzzy techniques to increase the sharpness of the image. This method uses a simple fuzzy membership function that assigns the pixel value of a given channel to a range between zero and one depending on the threshold value. This method will be applied to each color channel of the image to be processed to obtain an image with smooth and precise color quality. This stage

Calculating the area of white spots on the lungs of patients with COVID-19 using ... (Retno Supriyanti)

begins with cropping the input image. Cropping algorithm using the polygonal method crop, where the process is to cut an image using a rectangular shape many to be mapped using points with coordinates X and Y. The function of cropping in this experiment is to separate X-ray images of the lung organs from other areas using the polygonal crop method. By using the polygonal crop method, the mapping will be carried out using points with X and Y coordinates which will form a polygonal shape that can select parts of the lungs from the X-ray image, as shown in Figure 2.

Table 1. Examples of input data	
Normal Patient	COVID-19 Patient
	
	
	

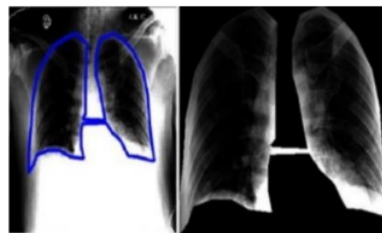

Figure 2. An example of the cropping process in this research

3.3. Sauvola thresholding

Segmentation is a process to obtain the area of the desired object in an image by separating the object from its background. This separation process aims to facilitate the classification and area calculation processes more precisely and accurately [33]. Thresholding is an image segmentation method in which the process is based on differences in the image's gray level to separate the object and its background. An image resulting from thresholding can be presented in the form of a histogram to determine the distribution of pixel intensity values in an image-specific part of the image so that the histogram can be properly partitioned and the threshold value can be determined [34]. Sauvola thresholding is the development of the Niblack algorithm. Sauvola is a valuable local thresholding technique for images with non-uniform backgrounds, especially for text recognition. This method will calculate multiple thresholds for each pixel using a unique formula that considers the mean and standard deviation of the local environment [35]. In the Sauvola method, the threshold value $T(x, y)$ is calculated using (1):

$$t(x, y) = m(x, y) \left[1 + k \left(\frac{s(x, y)}{R} - 1 \right) \right] \quad (1)$$

with $t(x, y)$ is thresholding, k is parameters that are positive in the range $[0.2, 0.5]$, R is maximum value of standard deviation, and $s(x, y)$ is standard deviation.

4. RESULTS AND DISCUSSION

Pre-processing is the initial process in digital image processing that aims to improve image quality by removing noise, increasing contrast/brightness, sharpening object edge intensity, and removing blurry effects. In this research, pre-processing is carried out because the input image contains noise, affecting the experimental results. In this research, all input images will be resized to a size of 500×500 pixels. As described above, in the pre-processing, we used the tuned tri-threshold fuzzy intensification operator method to improve image quality. Figure 3 is an example histogram of an X-ray image of the lungs of a COVID-19 patient. This histogram serves to express the distribution of the pixel intensity of an image. Figure 3(a) is an original image, Figure 3(b) is a histogram of the original image, while Figure 3(c) is an image histogram after processing using a tuned tri-threshold fuzzy intensification operator. If we compare the histogram in Figure 3(b) with Figure 3(c), it can be seen that there are differences in the distribution of the intensity of the image pixels. In Figure 3(b), it can be seen that the distribution of pixel intensity is limited to a specific value. In contrast, in Figure 3(c), it can be seen that the histogram with pixel intensities is evenly distributed over the entire range. This case indicates that after processing using the tuned tri-threshold fuzzy intensification operator method, an image with better quality will be obtained than the original image.

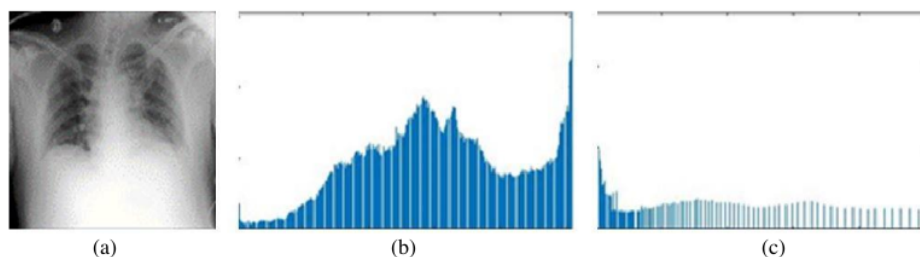

Figure 3. An example of the results of a tuned tri-threshold fuzzy intensification operator on an image of the lungs of a patient with COVID-E (a) original image, (b) original histogram before processing, and (b) histogram after processing 19

In this research, not all parts of the X-ray image of the lungs are used; only parts of the lungs are used, so parts other than the lungs will be discarded. Therefore, cropping is done using the polygonal crop method to determine precisely which part of the image contains the desired object area to be separated between the required object area and other parts that are not needed. This case can help detect the desired part, namely the lung part. As described above, the algorithm used to perform cropping uses the polygonal crop method, an example shown in Figure 1.

The segmentation in this research uses the Sauvola thresholding method, which is a modified local thresholding technique from the Niblack method [35]. The selection of the Sauvola thresholding method as a segmentation method is very fast in computing the threshold for each n-pixel. In addition, this Sauvola method can be used to segment images with non-uniform and blurred backgrounds. The Sauvola Thresholding method identifies image pixels based on the contrast approach at the edges of the image to minimize background variations. Table 2 is examples of the X-ray image segmentation results of the lungs of patients with COVID-19. The image used in this segmentation process is the cropped image.

Post-processing is the final stage in image processing, where the system can recognize the processed image. In this research, post-processing was carried out to mark the white spot objects in the X-ray image of the lungs using the labeling method. In this research, the labeled object is the white spot object contained in the image resulting from the white spot segmentation. After being segmented, the area of the lung object and white spots is calculated, as well as counting the number of white spots. The system will determine the coordinates, and the number of white spots detected for further search for parameters such as centroid, area, perimeter, and rectangle coordinates. Then using these parameters, the system can label the red rectangle on the white spot object and calculate the lung area and white spot. To calculate the percentage of white spots using (2). Table 3 shows an example of labeling results on X-ray image segmentation of the lungs using the Sauvola thresholding method.

$$\text{White Spots Percentage} = \frac{\text{White Spots Area}}{\text{Lung Area}} \times 100\% \quad (2)$$

Table 2. Example results of lung segmentation and white spots on COVID-19 patients X-Ray images using the Sauvola thresholding method

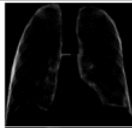
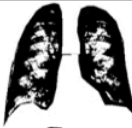

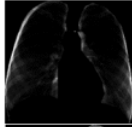


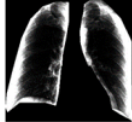



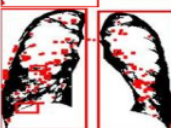




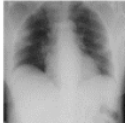

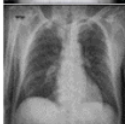



Image name	Cropped image	Image of lung segmentation	Image of white spots segmentation
Image 1			
Image 2			
Image 3			

Table 3. Example of labeling results on lung X-ray image segmentation

Image	Labelling result	Lung area (pixel)	White spot area (pixel)	Number of white spots	White spots Percentage (%)
Covid1		55361.3	25689.8	163	46.4039
Covid2		78108.1	41204.9	124	52.7537
Covid3		39584.8	20753.5	83	52.428
Normal1		47548.5	22500.4	32	47.3209
Normal2		58381.5	26340	52	45.117
Normal3		48185.4	21511.1	37	44.6424

Referring to Table 3, in some data samples obtained test results that are not under the initial hypothesis, where should the X-ray image data of patients with COVID-19 obtained a smaller lung area, a larger white spot area, and the number of white spots are more when compared to the test results on normal patient lung X-ray images, and vice versa. In addition, several anomalies of test results from data samples, both lung X-ray image data of patients with COVID-19 and normal patients, can be seen in Table 4.

Table 4. Examples of the results on the X-ray image of the lungs

Image name	Image	Lung area (pixel)	White spot area (pixel)	Number of white spots	White spots Percentage (%)	Test result
Covida		68645.4	34584.4	40	50,3812	Failed
Covidb		36918.5	18110.9	55	49,0564	Failed
Covide		94542.6	43854.3	170	46,3858	Failed
Normala		61121.6	35870.4	114	58,6869	Failed
Normalb		81084.1	44363.1	195	54,7125	Failed
Normalc		75849.1	39885.9	183	52,5859	Failed

The inaccuracy of the test results with this initial hypothesis can occur due to various things, one of which is image quality. Image quality consists of several parameters, including brightness, contrast, sharpness, and the image's resolution is not good. In this experiment, we use pre-processing to improve image quality, but there is no improvement in quality in some data after pre-processing. This case can happen because the quality parameters of the image are inferior, so the quality cannot be improved using the pre-processing method contained in the system. In addition to the parameters mentioned above, another thing that can cause the poor quality of an X-ray image is the poor quality of the machine and the paper film used during the X-ray process, so that the final result is an image with poor quality.

Based on the sample test results in Table 4, several test results were not following the initial hypothesis. For example, in the X-ray image of the lungs of patients with COVID-19, the parameter values of the test results in the form of area and number of white spots are the same as the test results for the normal patient lung. Even if the image is seen visually, the image appears to have many spots white. On the other hand, in some test results found in normal lungs, the parameter values of the test results in the form of area and number of white spots are the same as the test results for the lung test data group of patients with COVID-19, even though if the image is seen visually, the image appears to have clean lungs. For the system to work optimally and obtain segmentation results following the initial hypothesis used as a reference for system test results, it is necessary to have an input image with image quality parameters such as brightness, contrast, sharpness, and resolution-the good one. In addition, because there is a process of resizing the image to a size of 500x500 pixels, the input image should be at least the same size as the resize resolution of 500x500 pixels. The image does not experience information degradation. We compared segmentation using the Souvola Thresholding method and conventional segmentation methods to measure the algorithm's performance that we propose in this paper; the results are shown in Table 5.

According to Table 5, it can be seen that there is a significant difference in lung segmentation using the conventional segmentation method compared to the Souvola Thresholding method. In the conventional segmentation method, we cannot calculate the lung area as a whole, but we must calculate the right and left

Calculating the area of white spots on the lungs of patients with COVID-19 using ... (Retno Supriyanti)

parts of the lung one by one. Calculating lung area separately for right and left gives results in the system not being able to automatically calculate the area and number of white spots on the lungs. Even though these two variables are pretty decisive in classifying the severity of COVID-19 later, meanwhile, by using the Sauvola Thresholding segmentation method, we can measure the lung area as a whole without having to separate the left or right parts so that it will be easier to calculate the number and area of white spots in the lungs. Based on the advantages of using the Sauvola Thresholding method, we used this method in calculating the lung area and the white spots contained therein. The implementation of the Sauvola thresholding method in calculating lung area, area, and the number of white spots is shown in Table 6.

Referring to Table 6, in the Sauvola thresholding method, the test success rate on chest X-ray images of patients with COVID-19 is 71.11%, and the test success rate on chest X-ray images of normal patients is 54%. From the results we got, it can be concluded that the Sauvola thresholding method obtained an incomplete success rate in testing chest X-ray images of patients with COVID-19. This case can happen because the Sauvola thresholding method has several disadvantages for images that have low contrast; some objects from images that have low contrast will be lost, so that it will affect the accuracy of the segmentation results. In addition, when calculating the threshold of n-pixels, the Sauvola method uses interpolation for other pixels to speed up the computational process, thus reducing the accuracy in thresholding [34]. Apart from the factor of the Sauvola thresholding method algorithm, other factors that affect the accuracy of the test's success are that there are data anomalies in the input image used in the study, the poor quality of the input image will cause test results that are not as expected.

Table 5. Sauvola thresholding method vs conventional method

Conditions		Lung Area Range				
		Sobel	Prewitt	Robert	Canny	Sauvola
Right	Normal patient	35533 to 66646	35533 to 66646	35192 to 66562	35184 to 66437	-
	COVID-19	5607 to 59011	5607 to 59011	4452 to 61314	4896 to 65517	-
Left	Normal patient	31066 to 57600	31066 to 57600	30693 to 68288	30695 to 58206	-
	COVID-19	5868 to 53751	5868 to 53751	8485 to 52961	8457 to 52923	-
Whole lungs	Normal patient	-	-	-	-	27303,1 to 81084,1
	COVID-19	-	-	-	-	36918,5 to 121943

Table 6. Sauvola Thresholding method performance

	Succeed	Failed	Success Percentage
COVID-19 lung X-ray image	32 images	13 images	71%
Normal lung X-ray image	27 images	23 images	54%

5. CONCLUSION

In this research, pre-processing uses the tuned tri-threshold fuzzy intensification operator method, which modifies the histogram value of an image using a fuzzy technique carried out before the segmentation process can be used to improve the quality of the chest X-ray image so that the results are very influential in detecting lung objects and white patches from a chest X-ray image. Meanwhile, in the segmentation process, we use the Sauvola thresholding method, which is used to segment the lungs, and the white spots found on the X-ray image of the lungs can produce good segmentation results. However, in calculating the percentage of white spots in lung X-ray images using the Sauvola thresholding method, the average percentage of white spots for patients with COVID-19 is 56.35837111%, with a test success rate of 71.11% and the percentage of white spots for normal patients, of 50.941716% with a test success rate of 54%. This value is not maximized, but after comparison was made on the average result value of the percentage of white spots in patients with COVID-19 and normal patients, a significant difference was obtained, namely 5.41665511%, so it can be concluded that the system is said to be successful in testing the two data samples that have been given. So, it can be said that the results of white spot segmentation using the Sauvola Thresholding method can simplify the process of analyzing the image of a thorax X-ray for COVID-19 sufferers, thus obtaining more accurate, precise, and thorough image information compared to the results of analysis using the human sense of sight. Although the results of the white spot segmentation test on thorax X-ray images of patients with COVID-19 using the Sauvola method are not optimal, the Sauvola method is sensitive to low-contrast images, the interpolation method used in thresholding, and the input image quality is not good. So that the quality of the input image significantly affects the experimental results. In addition, the accuracy and precision at the time of cropping are very influential on image segmentation results. Anomalies of test results that occur in some test data samples can be caused by the poor quality of the input image. However, overall, the results of this research can be a means of transferring knowledge from medical personnel who are experienced in detecting

white spots on lung X-rays into a system so that inexperienced medical personnel can detect them quickly, precisely, and accurately.

ACKNOWLEDGEMENTS

We would like to thank the Ministry of Education, Culture, Research, and Technology, who provided funding for this research through the "Fundamental Research" scheme.




REFERENCES

- [1] T. Singhal, "A review of coronavirus disease-2019 (COVID-19)," *The Indian Journal of Pediatrics*, vol. 87, no. 4, pp. 281–286, Apr. 2020, doi: 10.1007/s12098-020-03263-6.
- [2] H. A. Rothan and S. N. Byarreddy, "The epidemiology and pathogenesis of coronavirus disease (COVID-19) outbreak," *Journal of Autoimmunity*, vol. 109, no. 10243, May 2020, doi: 10.1016/j.jaut.2020.102433.
- [3] "Coronavirus confirmed as pandemic by World Health Organization," *British Broadcasting Corporation*, 2020. <https://www.bbc.com/news/world-51839944> (accessed Aug. 01, 2020).
- [4] "Update data on COVID19 cases in Indonesia," *Ministry of Health of the Republic of Indonesia*, 2021. <https://covid19.go.id/>.
- [5] "COVID-19 and PCR Testing," *Cleveland Clinic*, 2020. <https://my.clevelandclinic.org/health/diagnostics/21462-covid-19-and-pcr-testing> (accessed Nov. 17, 2021).
- [6] M. D. McInnes *et al.*, "Imaging tests for the diagnosis of COVID-19," *Cochrane Database of Systematic Reviews*, vol. 9, Jun. 2020, doi: 10.1002/14651858.CD013639.
- [7] S. Kang *et al.*, "Optimization of a chest computed tomography protocol for detecting pure ground glass opacity nodules: A feasibility study with a computer-assisted detection system and a lung cancer screening phantom," *PLOS ONE*, vol. 15, no. 5, May 2020, doi: 10.1371/journal.pone.0232688.
- [8] X. Shao, R. Niu, X. Shao, Z. Jiang, and Y. Wang, "Value of 18F-FDG PET/CT-based radiomics model to distinguish the growth patterns of early invasive lung adenocarcinoma manifesting as ground-glass opacity nodules," *EJNMMI Research*, vol. 10, no. 1, 2020, doi: 10.1186/s13550-020-00668-4.
- [9] C. Huang *et al.*, "The prognostic significance of pure ground glass opacities in lung cancer computed tomographic images," *Journal of Cancer*, vol. 10, no. 27, pp. 6888–6895, 2019, doi: 10.7150/jca.33132.
- [10] K. Ichikawa *et al.*, "A phantom study investigating the relationship between ground-glass opacity visibility and physical detectability index in low-dose chest computed tomography," *Journal of Applied Clinical Medical Physics*, vol. 16, no. 4, pp. 202–215, Jul. 2015, doi: 10.1120/jacmp.v16i4.5001.
- [11] T. Hotta *et al.*, "Comparative postoperative outcomes of GGN-dominant vs single lesion lung adenocarcinomas," *Journal of Cardiothoracic Surgery*, vol. 15, no. 1, Dec. 2020, doi: 10.1186/s13019-020-01196-x.
- [12] W. Xue *et al.*, "Neutrophil-Lymphocyte ratio as a predictive factor of growing malignant pulmonary ground-glass opacity," *Cancer Management and Research*, pp. 5651–5655, Jul. 2021, doi: 10.2147/CMAR.S319190.
- [13] P. Chen, K. Chang, W. Tseng, C. Chen, and J. Chao, "Invasiveness and surgical timing evaluation by clinical features of ground-glass opacity nodules in lung cancers," *Thoracic Cancer*, vol. 10, no. 11, pp. 2133–2141, 2019, doi: 10.1111/1759-7714.13199.
- [14] W.-J. Li, F.-J. Lv, Y.-W. Tan, B.-J. Fu, and Z.-G. Chu, "Pulmonary benign ground-glass nodules: CT features and pathological findings," *International Journal of General Medicine*, vol. 14, pp. 581–590, Feb. 2021, doi: 10.2147/IJGM.S298517.
- [15] B. Cheng *et al.*, "Management for residual ground-glass opacity lesions after resection of main tumor in multifocal lung cancer: a case report and literature review," *Cancer Management and Research*, vol. 13, pp. 977–985, Feb. 2021, doi: 10.2147/CMAR.S290830.
- [16] W. Wang, J. Li, R. Liu, A. Zhang, and Z. Yuan, "Predictive value of mutant p53 expression index obtained from nonenhanced computed tomography measurements for assessing invasiveness of ground-glass opacity nodules," *OncoTargets and Therapy*, vol. 9, Mar. 2016, doi: 10.2147/OTT.S101874.
- [17] W. Ye *et al.*, "Detection of pulmonary ground-glass opacity based on deep learning computer artificial intelligence," *BioMedical Engineering OnLine*, vol. 18, no. 1, Dec. 2019, doi: 10.1186/s12938-019-0627-4.
- [18] R. Qu, Z. Hao, Y. Zhang, L. Bie, X. Fu, and N. Zhang, "Single-center experience of simultaneous bilateral uni-portal video-assisted thoracoscopic surgery for multiple ground-glass opacities," *Journal of Cardiothoracic Surgery*, vol. 15, no. 1, Dec. 2020, doi: 10.1186/s13019-020-01107-0.
- [19] M. Firmino, A. H. Morais, R. M. Mendoça, M. R. Dantas, H. R. Hekis, and R. Valentim, "Computer-aided detection system for lung cancer in computed tomography scans: Review and future prospects," *BioMedical Engineering OnLine*, vol. 13, no. 1, 2014, doi: 10.1186/1475-925X-13-41.
- [20] Y. R. Chillakuru *et al.*, "High precision localization of pulmonary nodules on chest CT utilizing axial slice number labels," *BMC Medical Imaging*, vol. 21, no. 1, Dec. 2021, doi: 10.1186/s12880-021-00594-4.
- [21] A. D. Pizzi *et al.*, "Radiomics-based machine learning differentiates 'ground-glass' opacities due to COVID-19 from acute non-COVID-19 lung disease," *Scientific Reports*, vol. 11, no. 1, Dec. 2021, doi: 10.1038/s41598-021-96755-0.
- [22] D. Toledo, P. Rannou, J.-P. Pommereau, A. Sarkissian, and T. Foujols, "Measurement of aerosol optical depth and sub-visual cloud detection using the optical depth sensor (ODS)," *Atmospheric Measurement Techniques*, vol. 9, no. 2, pp. 455–467, Feb. 2016, doi: 10.5194/amt-9-455-2016.
- [23] Z. Y.-Feng, J. L.-Ming, M. W.-Min, and H. Z.-Qiang, "Percutaneous computed tomography-guided lung biopsy of solitary nodular ground-glass opacity," *Journal of Cancer Research and Therapeutics*, vol. 11, no. 8, 2015, doi: 10.4103/0973-1482.162117.
- [24] X. Wang, L. Wang, W. Zhang, H. Zhao, and F. Li, "Can we differentiate minimally invasive adenocarcinoma and non-invasive neoplasms based on high-resolution computed tomography features of pure ground glass nodules?," *PLOS ONE*, vol. 12, no. 7, Jul. 2017, doi: 10.1371/journal.pone.0180502.
- [25] S. Peng *et al.*, "The role of chest CT quantitative pulmonary inflammatory index in the evaluation of the course and treatment outcome of COVID-19 pneumonia," *Scientific Reports*, vol. 11, no. 1, Dec. 2021, doi: 10.1038/s41598-021-87430-5.
- [26] R. Supriyanti, M. Alqaaf, Y. Ramadhani, and H. B. Widodo, "Morphological characteristics of X-ray thorax images of COVID-19 patients using the Bradley thresholding segmentation," *Indonesian Journal of Electrical Engineering and Computer Science (IJECS)*, vol. 24, no. 2, pp. 1074–1083, Nov. 2021, doi: 10.11591/ijeecs.v24.i2.pp1074-1083.
- [27] R. Supriyanti, A. K. Marchel, Y. Ramadhani, and H. B. Widodo, "Coronal slice segmentation using a watershed method for early




- identification of people with Alzheimer's," *TELKOMNIKA (Telecommunication Computing Electronics and Control)*, vol. 19, no. 1, Feb. 2021, doi: 10.12928/telkomnika.v19i1.15142.
- [28] R. Supriyanti, A. R. Subhi, Y. Ramadhani, and H. B. Widodo, "Coronal slices segmentation of MRI images using active contour method on initial identification of alzheimer severity level based on clinical dementia rating (CDR)," *Journal of Engineering Science and Technology*, vol. 14, no. 3, pp. 1672–1686, 2019.
- [29] R. Supriyanti, A. Chrisanti, Y. Ramadhani, and W. Siswandari, "Computer aided diagnosis for screening the shape and size of leukocyte cell nucleus based on morphological image," *International Journal of Electrical and Computer Engineering (IJECE)*, vol. 8, no. 1, pp. 150–158, Feb. 2018, doi: 10.11591/ijece.v8i1.pp150-158.
- [30] "Thorax radiology database," *The Italian Society of Medical and Interventional Radiology*, 2020. <https://sirm.org/?s=Radiologia+Toracica> (accessed Jan. 22, 2021).
- [31] P. Mooney, "Chest X-Ray images (Pneumonia)," *Kaggle*, 2010. <https://www.kaggle.com/datasets/paultimothymooney/chest-xray-pneumonia> (accessed Jan. 24, 2021).
- [32] M. Gorrochategui and M. Niknejad, "Pneumothorax," *Radiopaedia*, 2008. <https://radiopaedia.org/articles/pneumothorax> (accessed Jan. 24, 2021).
- [33] R. C. Gonzales and R. E. Woods, *Digital image processing*, 3rd ed. New Jersey: Prentice Hall, 2008.
- [34] F. Shafait, D. Keyers, and T. M. Breuel, "Efficient implementation of local adaptive thresholding techniques using integral images," in *Proceedings of SPIE - The International Society for Optical Engineering*, vol. 6815, 2008, doi: 10.1117/12.767755.
- [35] J. Sauvola and M. Pietikäinen, "Adaptive document image binarization," *Pattern Recognition*, vol. 33, no. 2, pp. 225–236, Feb. 2000, doi: 10.1016/S0031-3203(99)00055-2.

BIOGRAPHIES OF AUTHORS






Retno Supriyanti    is a professor at Electrical Engineering Department, Jenderal Soedirman University, Indonesia. She received her PhD in March 2010 from Nara Institute of Science and Technology Japan. Also, she received her M.S degree and Bachelor degree in 2001 and 1998, respectively, from Electrical Engineering Department, Gadjah Mada University Indonesia. Her research interests include image processing, computer vision, pattern recognition, biomedical application, e-health, tele-health and telemedicine. She can be contacted at email: retno_supriyanti@unsoed.ac.id.






Muhammad Rifqi Kurniawan    received his Bachelor degree from Electrical Engineering Department, Jenderal Soedirman University Indonesia. His research interest Image Processing field. He can be contacted at email: rifqikurniawan76@gmail.com.



Yogi Ramadhani    is an academic staff at Electrical Engineering Department, Jenderal Soedirman University, Indonesia. He received his MS Gadjah Mada University Indonesia, and his Bachelor degree from Jenderal Soedirman University Indonesia. His research interest including computer network, decision support system, telemedicine and medical imaging. He can be contacted at email: yogi.ramadhani@unsoed.ac.id.



Haris Budi Widodo    is an academic staff at Public Health Department, Jenderal Soedirman University, Indonesia. He received his Ph.D from Airlangga University Indonesia. Also, He received his M.S degree and bachelor degree from Gadjah Mada University Indonesia. His research interest including public health, e-health and telemedicine. He can be contacted at email: haris.bwidodo@unsoed.ac.id.

paper 7

ORIGINALITY REPORT

13%
SIMILARITY INDEX

8%
INTERNET SOURCES

9%
PUBLICATIONS

4%
STUDENT PAPERS

MATCH ALL SOURCES (ONLY SELECTED SOURCE PRINTED)

1%

★ Submitted to University of Northampton
Student Paper

Exclude quotes Off
Exclude bibliography On

Exclude matches Off