

Effectiveness of various feed supplement on villi characteristics, feed digestibility, and liver-kidney function of broiler chickens

by Emmy Susanti 1

Submission date: 31-Jan-2023 11:17AM (UTC+0700)

Submission ID: 2003074234

File name: Bu_Emmy_1.docx (221.84K)

Word count: 3529

Character count: 20046

1 Effectiveness of various feed supplement on villi characteristics, feed digestibility, and liver-kidney function of broiler chickens

Abstract

1 The research aimed to identify the effect of different feed supplements on the morphometry of duodenum villi, the protein and fat digestibility, and liver and kidney function of broilers. The study used 180 unisex DOCs with an initial body weight of 40.40 ± 2.85 g. The experimental study was conducted in a Completely Randomized Design with six feed supplement treatments, i.e., the non-supplemented feed (negative control), antibiotic (positive control), probiotic, acidifier, phytobiotic, and combined feed supplements. Each treatment was replicated six times. The result showed that feed incorporated with different additives had a highly significant effect ($P < 0.01$) on the morphometry of duodenum villi (length, width, and crypt depth); a non-significant effect ($P > 0.05$) on metabolic energy and protein and fat digestibility of broilers, and a significant effect ($P < 0.05$) on the level of serum glutamic oxaloacetic transaminase and serum glutamic pyruvic transaminase (SGOT and SGPT), uric acid, creatinine, ureic, and blood albumin. Conclusively, feed supplements consisted of probiotics, acidifiers, probiotics, and their combinations have increased the size of duodenum villi, and the performance of liver and kidneys of broilers much better than antibiotics alone. Although, this study reported found that these supplements could not increase protein and fat digestibility.

Keywords: broiler chickens; feed digestibility; feed supplements; liver and kidney function; duodenal villi

Introduction

Broiler meat in Indonesia contributes as high as 71.49% to national meat production (Directorate General of Livestock and Animal Health, 2020) due to technology manipulation that allows shorter maintenance. Broilers are generally harvested at 4-5 weeks old with an average body weight of 1550–2020

g/head. The high performance of broilers cannot be separated from feed quality and digestibility, as well as the performance of duodenal villi without causing disorder in the liver and kidney function nor residue in the meat. The characteristics of modern broilers are fast growth and high body fat; therefore, they need a proper level of feed protein and fat. Also, quality feed has a high digestibility (Arifin & Pramono, 2016; Bryan & Classen, 2020).

There have been many types of feed supplements for broilers, especially after using antibiotics as a growth promoter was banned. Feed producers and famers have attempted many self-mixing to create a substitute for antibiotics that can gain feed efficiency (Wiradimadja et al., 2018). The tropical wet climate in Indonesia allows high temperature and humidity throughout the year, so it takes feed supplement to support the high performance of broilers. The popular feed supplements include probiotics, acidifier, phytobiotic, and the combination of probiotic, acidifier, and phytobiotic. Probiotic is offered to broilers to improve growth, feed digestibility, and body immune. There have been many probiotic products containing microbes, such as *Lactobacillus* sp., *Rhodopseudomonas* sp., *Actinomycetes* sp., *Streptomyces* sp., *Bacillus Subtilis*, and yeast (Abdurrahman & Yanti, 2018). Acidifiers in feed maintain the balance of microbes in the digestive tract by maintaining the pH, thus improving protein absorption (Yendi et al., 2014; Abdurrahman & Yanti, 2018). Feed supplements to substitute antibiotics should not render toxicity in chickens (Akbar & Hari, 2017).

Feed supplements to substitute antibiotics should not render toxicity in chickens (Kendran et al., 2017). Feed supplement has its advantages and drawbacks; therefore, its effectiveness on duodenum, digestibility, and the function of liver and kidneys in broilers needs to investigate.

This study aims to identify the effectiveness of different feed supplements to improve the performance of duodenal villi, liver, and kidney function. The effect of protein and fat digestibility was investigated.

Materials and Methods

Animals and supplements

The materials in this study were 180 DOCs unisex broilers (40.40±2.85 g initial BW) previously vaccinated with live Newcastle Disease (ND), IB-ND KV, and transmute IBD. Broilers were randomly allotted to individual cages 60x60X35 cm, five chickens each. The basal feed was commercial feed, while the supplement consisted of (1) antibiotic,

(2) probiotic, (3) acidifier, (4) phytobiotic (garlic, ginger, and turmeric combined), (5) combined of feed supplements of probiotic, acidifier, and phytobiotic. All feed supplements in form of powder were incorporated into the commercial feeds. Table 1 presents the nutrient content of the feed supplement.

The antibiotics contains 25 mg/kg feed tetracyclines HCl, and the probiotic (2.5g/kg feed) contained (5.4×10^7 cfu/g *Lactobacillus* sp. and 2.3×10^8 cfu/g *Bacillus* sp.). The acidifier contained 450 g fumaric acid, 195 g lactic acid, 10 g citric acid, 2 g/kg feed propionic and formic acids. The phytobiotics were composed of 200 g garlic, 400 g turmeric powder, 400 g ginger powder, and offered to broilers as much as 1 g/kg feed. The combined of feed supplements were composed of 0.83 g/kg feed probiotic (33.33% probiotics level), 0.67 g/kg feed acidifier (33.33% acidifier level), and 0.33 g/kg feed phytobiotic (33.33% phytobiotics level). The supplements in this study are commercial feed supplements commonly used by the famers after the prohibition of antibiotics. The dosage of supplementation followed that printed on the label of each supplement.

Experimental Design

The researchers experimented with a Completely Randomized Design, using six treatments of feed supplements, namely non-supplement (negative control), antibiotics (positive control), probiotics, acidifier, phytobiotic, and combined feed supplements. Each treatment contained five broilers and had six replicates.

The broilers were offered commercial feed/basal feed for ten days. Before treatments were offered, a preliminary phase conducted for four days fed the broilers with 25% treatment feed + 75% commercial feed (Day 1), 50% treatment feed + 50% commercial feed (Day 2), 75% treatment feed + 25% commercial feed (Day 3), 100% treatment feed since Day 4 onwards.

The treatments were offered when the broilers reached the age of 14 through 35 days. Feed and drinking water were provided ad libitum, feed intake was recorded daily,

Table 1. Nutrient content of treatment feed

Treatments	Water, %	Crude protein, %	Crude lipid, %	Crude fiber, %	Ash, %
Basal feed	13.67	20.30	5.64	5.42	6.89
Basal feed+ Antibiotic	13.60	20.30	5.62	5.42	6.88
Basal feed+ Probiotic	13.85	20.34	5.80	5.38	7.02
Basal feed+ Acidifier	13.66	20.30	5.60	5.45	6.89
Basal feed+ Phytobiotic	13.82	20.32	5.76	5.42	7.02
Basal feed+ (probiotic, acidifier, and phytobiotic combined)	13.86	20.36	5.72	5.39	6.81

Note: The result of proximate analysis of Laboratory of Nutrition and Feed of Animal Science Faculty, Jenderal Soedirman University (2019)

and body weight was measured once a week. The temperature and humidity of the cage were measured in the morning, midday, and afternoon. When the broilers were 35 days old, blood samples were drawn from the brachialis vein of the chickens in each unit to obtain data on liver and kidney function. Then, the broilers were slaughtered, the carcass was weighed, and the duodenum was removed to observe the villi. The obtained data were subjected to the analysis of variance, and any significant effects were followed up with the Dunnet test.

Creating Histology Microscope Slide and Measuring the Duodenal Villi

The histology microscope slide was created based on a method by Zainuddin et al. (2016) where the small intestines were removed after the bird was slaughtered. The small intestines were stretched, and the duodenum was cut and washed from fat and feed residue using 0.9% physiological NaCl. The histology microscope slide was created using Hematoxylin Eosin (HE). Duodenum sampled was cut 2-cm long, fixated in 10% neutral buffer formalin, and let soak for 24-48 hours. The samples were dried and dehydrated by soaking into 80%, 90%, and 100% alcohol and absolute alcohol with two replications, two hours each. The next step, or clearing, put the samples into xylol for 30 minutes and repeated three times.

Following the clearing process, the sample was infiltrated by soaking the samples in infiltration paraffin for 30 minutes and repeated three times in different paraffin. Then, the samples were embedded in a paraffin block and let sit for at least 24 hours before the cutting and coloring process. In the last step, which is coloring, the samples were sliced using a 4 μ m microtome, placed on a glass object, and HE-colored. The microscope slide was covered with glass-covered and sealed with adhesive tape. The ready slides in glass objects were observed and measured using a computer-aided microscope.

The intestinal villi were measured using a method by Iji et al. (2001), namely a) villi height (μ m) by measuring the highest distance from the villi; b) villi width (μ m) by measuring the apical width and basal width, and averaged. c) The crypt depth (μ m) by measuring the deepest crypt depth.

Measuring the digestibility of protein and fat digestibility

The digestibility of protein and fat was measured when the broilers were 35 days old using a total collection method for seven days. Broilers with similar weights were selected from each treatment. The feces collected in a container was sprayed with HCl 0.2 N every three hours to prevent the N evaporation and then weighed. The feces were sun-dried to obtain the air-dried weight, then oven-dried at 60°C for 24 hours to get the dry weight. Ten percent of the sample was

12

taken to analyze the crude protein (Kjeldahl method) and crude fat (Soxhlet method). Protein or fat digestibility is the amount of digested protein or fat that is expressed in percent or calculated using a formula by Anggorodi (1995).

The analysis of liver and kidney function

The blood sample was drawn when the broilers were 35 days old from the brachialis vein to obtain the data of liver and kidney function. The blood sample was centrifuged at 3000 rpm speed for 10-15 minutes. The data of liver function was analyzed for SGOT (serum glutamic oxaloacetic transaminase) and SGPT (serum glutamic pyruvic transaminase) activities. The serum using an Auto analyzer (Refloton (R) plus). A drop of blood was placed on a kit slide for each parameter and inserted into an AutoAnalyzer. The automated reading was ready after a few minutes.

Data on kidney function was obtained by examining the uric acid, creatinine, ureic, and albumin. As much as 20 μ L serum for each variable was added with a solution of reagent 1 (buffer) and reagent 2 (starter) using different types of a reagent according to the variables. The serum and reagent were mixed, and the automated reading was performed by the Auto-analyzer Cobas Mira Instrument DIRUI BCC-30000. The analysis used a Biocon Diagnostic MCD-900 test kit quantitatively. Data on kidney function was obtained by examining the uric acid, creatinine, ureic and albumin. As much as 20 μ L serum for each variable was added with a solution of reagent 1 (buffer) and reagent 2 (starter) using different types of reagent according to the variables. The serum and reagent were mixed, and the automated reading was performed by the Auto-analyzer Cobas Mira Instrument DIRUI BCC-30000. The analysis used a Biocon Diagnostic MCD-900 test kit quantitatively.

Results and Discussion

Characteristics of Duodenal Villi

The small intestine is the main place for chickens to digest and absorb nutrients (Zhang & Chen, 2019). The anatomy of the small intestines is divided into three parts: duodenum, jejunum, and ileum. In broilers, the duodenum is the smallest part with the biggest diameter in the intestine and a circular mucosa fold (Zainuddin et al., 2014). It performs chemical digestion on food with the help of digestive enzymes which are mostly derived from the pancreas, and the villi are longer than the jejunum and ileum (Metzler-Zebeli et al., 2018). The longer the intestinal villi, the broader the surface for optimum nutrient absorption (Satimah et al., 2019). The size of duodenal villi of broilers consuming feed supplement to substitute antibiotics is presented in Table 2.

Table 2. The size of chicken duodenal villi

Treatments	Villi length, μm	Villi width, μm	Crypt depth, μm
Basal feed (negative control)	530.23 \pm 15.73a	101.29 \pm 4.52a	42.48 \pm 2.93a
Basal feed+ Antibiotic (positive control)	497.02 \pm 32.28a	93.27 \pm 4.575a	38.61 \pm 2.61a
Basal feed+ Probiotic	547.54 \pm 21.21b	101.92 \pm 2.77a	50.65 \pm 2.62b
Basal feed+ Acidifier	602.84 \pm 9.97b	117.42 \pm 4.15b	48.53 \pm 5.61b
Basal feed+ Phytobiotic	732.268 \pm 18.97c	101.54 \pm 6.50a	51.05 \pm 1.68b
Basal feed+ Combined feed supplements	724.96 \pm 12.83c	104.42 \pm 4.87a	51.86 \pm 2.73b

Note: Different superscripts within column show a highly significant difference (<0.01)

Table 3. Metabolizable energy value, protein and lipid feed digestibility of broiler fed treatments

Treatments	Protein digestibility, %	Fat digestibility, %
Basal feed (negative control)	82.77 \pm 3.84	70.54 \pm 3.78
Basal feed+ Antibiotic (positive control)	82.08 \pm 1.69	72.81 \pm 2.36
Basal feed+ Probiotic	84.50 \pm 2.02	71.04 \pm 2.51
Basal feed+ Acidifier	85.83 \pm 1.58	72.97 \pm 1.12
Basal feed+ Phytobiotic	84.88 \pm 2.24	71.46 \pm 1.68
Basal feed+ combined feed supplement	86.68 \pm 3.59	70.47 \pm 2.61

Table 2 shows that feed incorporated with different supplements had a highly significant difference ($P<0.01$) on villi morphometric (length, depth, and crypt depth) of broilers' duodenum. Meanwhile, the non-supplemented feed fortified with antibiotics had the same effect on the length and width of duodenal villi. The dose of antibiotics incorporated in the feed could inhibit the pathogenic bacteria but created residuals that blocked the epithelial. Therefore, it could not stimulate the development of villi length and depth and the crypt depth of the duodenal villi. In contrast, acidifier, phytobiotic,

and the combined feed supplements could inhibit the pathogenic bacteria and stimulate the development of villi (villi length and width and crypt depth) (Table 3).

The acidifier and the active compounds in the phytobiotic (allicin, curcumin, ingenol, and shogaol) exhibit high bactericidal and antivirus properties and positive effect on regulating the population of the intestinal bacteria (Leeson et al., 2005; Adil et al., 2010). The essential oil in garlic, turmeric, and ginger can be used as natural antibiotics because it can inhibit pathogenic bacteria (Adli et al., 2019). In a proper amount, probiotics as living organisms would reduce the population of pathogens in the intestinal and contributes positively to the digestive system (Hamida et al., 2015). Probiotics can increase the lactic acid bacteria in the chicken intestines, and garlic, turmeric, and ginger can balance the non-pathogenic bacteria and lower the level of pathogenic bacteria (Sjofjan et al., 2020).

Duodenum consists of four layers, tunica mucosa, submucosa, muscular, and serosa. The mucosa consists of a) columnar epithelial, and between the cells are goblet cells, b) lamina propria, and c) muscularis mucosa. Tunica mucosa has intestinal villi, the submucosa is a connective tissue with many blood vessels and lymph, and tunica muscularis

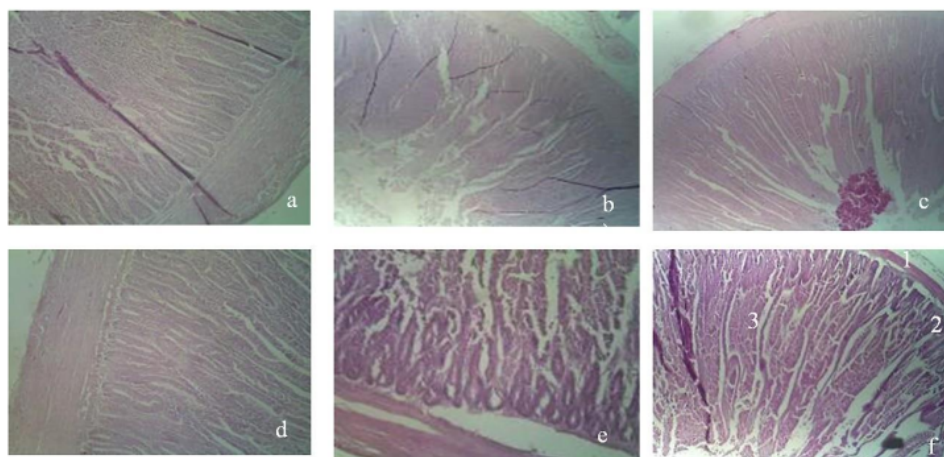

Fig. 1. Histology of duodenal villi of each treatment: a) non-feed supplement, b) antibiotic, c) probiotic, d) acidifier, e) phytobiotic and f) combined treatments.

1. Tunica serosa
2. Tunica muscularis
3. Tunica mucosa

are smooth muscles composed as fibers. Liberkhun duodenal gland, composed of linear cylindrical epithelial cells, produces mucus and some enzymes for peptide, carbon dioxide, and fat. Liberkhun gland culminates in the crypt in the intestinal villi (Mardhiah, 2015) as presented in Figure 1.

Protein and fat digestibility

Digestible nutrients are defined as the proportions that are not excreted in feces or assumedly absorbed by the broilers. The digestibility of protein and fat of broilers are $64.60 \pm 11.91\%$ and $77.02 \pm 10.40\%$, respectively (Andriyanto et al., 2016).

The present study demonstrates that feed supplements do not significantly affect ($P>0.05$) the energy metabolism and digestibility of protein and fat. Feed supplement treatments (antibiotics, probiotics, phytobiotic, and acidifiers) can kill pathogenic bacteria without damaging the membranes of digestive tracts but thinning the cell wall; consequently, it improves the intestines absorbability of feed substances that the body needs. This study observed that either antibiotic treatments or other treatments had a similar effect on protein and fat digestibility. However, the side effects of antibiotics include the increased villi density and length as well as the intestinal surface because antibiotics kill both pathogenic and commensal bacteria, thus decreasing the function of small intestines and nutrient digestibility (Murugesan et al., 2015; Zhang & Chen, 2019). Furthermore, antibiotics hamper the development of chicken by inhibiting (1) DNA replication, (2) ribonucleic acids (RNA) and protein synthesis, (3) cell division, differentiation, and development, (4) folic acid metabolism, or (5) membrane cells and the synthesis of microorganisms in cell walls that are responsible for the infection spread (Mund et al., 2017). Incorporating probiotics and organic acid (acidifier) in drinking water or feed of broilers is increasing the absorption by improving the performance of digestive enzymes so it affects the increased digestibility and absorption of substances, especially fiber and protein (Hume, 2011; Pio et al., 2017). Phytogenic feed additives are the accepted alternative strategy to enhance animal performance because phytogenic feed additives exhibit antibacterial, antifungal, antioxidant, and anti-inflammatory properties that altogether improve broiler performance (Hai et al., 2020; Candinegara, 2020).

Liver-Kidney Function

The liver and kidney are vital organs for detoxification and secretion. The chemo tactical factor and chemical compounds would lead to degeneration and necrose in the liver and kidneys characterized by the accumulation of monocyte cells (Sugito et al., 2007; Mardhiah 2015).

Table 4 shows that feed incorporated with different feed supplements significantly affected ($P<0.05$) the Serum Glutamic Oxaloacetic Transaminase (SGOT), and Serum Glutamic Pyruvic Transaminase (SGPT) of broilers. The SGOT and SGPT of broilers identified in this study is within the normal range which, according to Kiran et al. (2015), is $58.5 \mu\text{g/mL}$ and $24.40 \mu\text{g/mL}$, respectively. The SGOT and SGPT of broilers offered with antibiotics-supplemented feed were different from those with non-supplemented feed or supplemented with probiotic, acidifier, phytobiotic, and the combined supplements. Accordingly, the antibiotic-supplemented feed would increase the work of the liver and potentially damages the hepatic cells. It confirms a previous study (Butaye et al., 2003) that when a low dose of antibiotic is absorbed regularly, in the long run, would damage the liver whose vital function is detoxification of toxic substance.

Table 4. The function of broiler's liver offered with supplemented feed

Treatments	SGOT, $\mu\text{g/L}$	SGPT, $\mu\text{g/L}$
Basal feed (negative control)	19.43 \pm 3.65a	34.67 \pm 5.22a
Basal feed+ Antibiotic (positive control)	29.18 \pm 4.52b	56.76 \pm 5.19b
Basal feed+ Probiotic	19.26 \pm 2.82a	39.69 \pm 5.32a
Basal feed+ Acidifier	22.46 \pm 6.11a	39.69 \pm 9.48a
Basal feed+ Phytobiotic	22.46 \pm 4.79a	36.98 \pm 6.44a
Basal feed+ combined feed supplement	22.21 \pm 5.23a	35.93 \pm 4.56a

Note: Different superscript within column shows significant difference ($P<0.05$)

Recent studies on the influence of organic acids, probiotics, phytobiotic as a growth promoter for broiler chickens reported that the supplements did not increase SGOT and SGPT because they could decimate the pathogenic bacteria and inhibit bacteria translocation from the intestines to the other organs, thus reducing the liver inflammation (Winarsih et al., 2008; Al-Saad et al., 2014; Habibu et al., 2018; Taer et al., 2020).

The main function of the kidney is excreting the Non-protein Nitrogen Compound (NPN) which is the by-product of the body metabolism of nucleic acid, amino acid, and protein including urea, creatinine, and uric acid (Imtiaz et al., 2020; Maiuolo et al., 2016; Verdiansah, 2016). The level of uric acid, creatinine, ureic, and albumin of broilers according to Ding et al. (2020) are $199.76 \pm 21.29 \mu\text{mol/L}$, $9.16 \pm 1.57 \mu\text{mol/L}$, $0.71 \pm 0.20 \mu\text{mol/L}$, and $9.16 \pm 1.57 \text{ g/L}$, respectively. This study reported a lower level of those substances, namely 3.26 ± 0.02 - $4.42 \pm 0.65 \text{ mg/dL}$, 2.34 ± 0.06 - $3.80 \pm 0.04 \text{ mg/dL}$, 3.72 ± 0.17 - $4.64 \pm 0.94 \text{ mg/dL}$, and 1.45 ± 0.45 - $3.88 \pm 0.82 \text{ g/dL}$, respectively.

Table 5. Kidneys function of broilers offered with supplemented feed

Treatments	Uric acid, mg/dL	Creatinine, mg/dL	Ureic, mg/dL	Albumin, g/dL
Basal feed (negative control)	3.29±0.02a	2.34±0.06a	3.82±0.22a	1.45±0.45a
Basal feed+ Antibiotic (positive control)	4.42±0.65b	3.80±0.04b	4.64±0.94b	3.88±0.82b
Basal feed+ Probiotic	3.26±0.02a	2.40±0.11a	3.75±0.35a	1.56±0.21a
Basal feed+ Acidifier	3.33±0.04a	2.36±0.02a	3.72±0.17a	1.62±0.53a
Basal feed+ Phytobiotic	3.34±0.12a	2.40±0.18a	3.77±0.34a	1.57±0.20a
Basal feed+ combined feed supplement	3.35±0.12a	2.41±0.24a	3.78±0.12a	1.76±0.28a

Note: different superscripts within column show significant difference ($P < 0.05$)

Our study demonstrated that the feed supplement significantly affected ($P < 0.05$) the level of uric acid, creatinine, ureic, and albumin in the blood of broilers (Table 5). The accumulated antibiotics have a nephrotoxic effect derived from cationic amino that can damage the proximal tubular epithelial cells in the kidneys by binding the phosphoinositide; as a result, the filter process is inhibited and the level of uric acid, creatinine, ureic, and albumin increase (Pazhayattil & Shirali, 2014). The increased ureic, creatinine, and albumin is indicative of the declining function of kidneys (Verdiansyah, 2016).

Antibiotics tend to deteriorate kidneys' function as demonstrated by the high level of uric acid, creatinine, ureic, and albumin. It is because antibiotics not only fight the infectious bacteria but also kill all bacteria; consequently, it disturbs the livestock health, especially the liver and kidneys function (Hume, 2011; Śliżewska et al., 2019). It is recommended to use the common alternative of feed additives, such as probiotics, prebiotic, enzymes, organic acids, immunostimulants, bacteriocin, bacteriophage, photogenic, phytoncides, nanoparticles, and essential oils. The alternative feed additives are safer because they improve the broiler's performance without disturbing kidney function nor leaving residual traces in the meat, liver, kidneys, skin, and fat (Mehdi et al., 2018; Habibu et al., 2018).

Conclusion

Feed supplement alternatives (probiotics, acidifier, and phytobiotics) could improve the size of duodenal villi and the performance of liver and kidney in broilers better than antibiotics, although it could not increase the digestibility of protein and fat.

Acknowledgements

The authors express their attitude to Universitas Jenderal Soedirman for funding the research through Applied Leading Research Grant UNSOED in 2020, with Decree No: 118/UN23.18/PT.01.05/2020.

Effectiveness of various feed supplement on villi characteristics, feed digestibility, and liver-kidney function of broiler chickens

ORIGINALITY REPORT

15%

SIMILARITY INDEX

14%

INTERNET SOURCES

7%

PUBLICATIONS

1%

STUDENT PAPERS

PRIMARY SOURCES

1	www.agrojournal.org Internet Source	9%
2	www.ncbi.nlm.nih.gov Internet Source	1%
3	A Apriandi, K Tarman, P Sugita. " In vivo sub chronic toxicity evaluation of the methanol extract of Linnaeus in rats ", IOP Conference Series: Earth and Environmental Science, 2019 Publication	1%
4	Submitted to Mansoura University Student Paper	1%
5	www.tandfonline.com Internet Source	<1%
6	studentsrepo.um.edu.my Internet Source	<1%
7	Sullivan, D. H., W. J. Carter, W. R. Warr, and L. H. Williams. "Side Effects Resulting From the Use of Growth Hormone and Insulin-like	<1%

Growth Factor-I as Combined Therapy to Frail Elderly Patients", The Journals of Gerontology Series A Biological Sciences and Medical Sciences, 1998.

Publication

8	repository.ung.ac.id Internet Source	<1 %
9	www.cipav.org.co Internet Source	<1 %
10	www.japsonline.com Internet Source	<1 %
11	www.scientizepublishers.com Internet Source	<1 %
12	rjas.ro Internet Source	<1 %
13	www.pubmedcentral.nih.gov Internet Source	<1 %
14	Elly Tugiyanti, Ning Iriyanti, Yosua Sujud Apriyanto. "The effect of avocado seed powder (<i>Persea americana</i> Mill.) on the liver and kidney functions and meat quality of culled female quail (<i>Coturnix coturnix japonica</i>)", Veterinary World, 2019 Publication	<1 %
15	mdpi-res.com Internet Source	<1 %

Santanu Das, Ezgi Özkurt, Tulsi Kumari Joishy, Dibyayan Deb, Ashis K. Mukherjee, Falk Hildebrand, Mojibur R. Khan. "A single dietary factor, daily consumption of a fermented beverage, can modulate the gut microbiome within the same ethnic community", Cold Spring Harbor Laboratory, 2023

Publication

Exclude quotes Off

Exclude matches Off

Exclude bibliography Off